

Hernia de Disco Cervical

Abordaje anterior

Dr. Gabriel Jungberg

Doc. Ads. de Neurocirugía,
Facultad de Medicina, UBA
División Neurocirugía,
Hospital Ignacio Pirovano

Anatomía



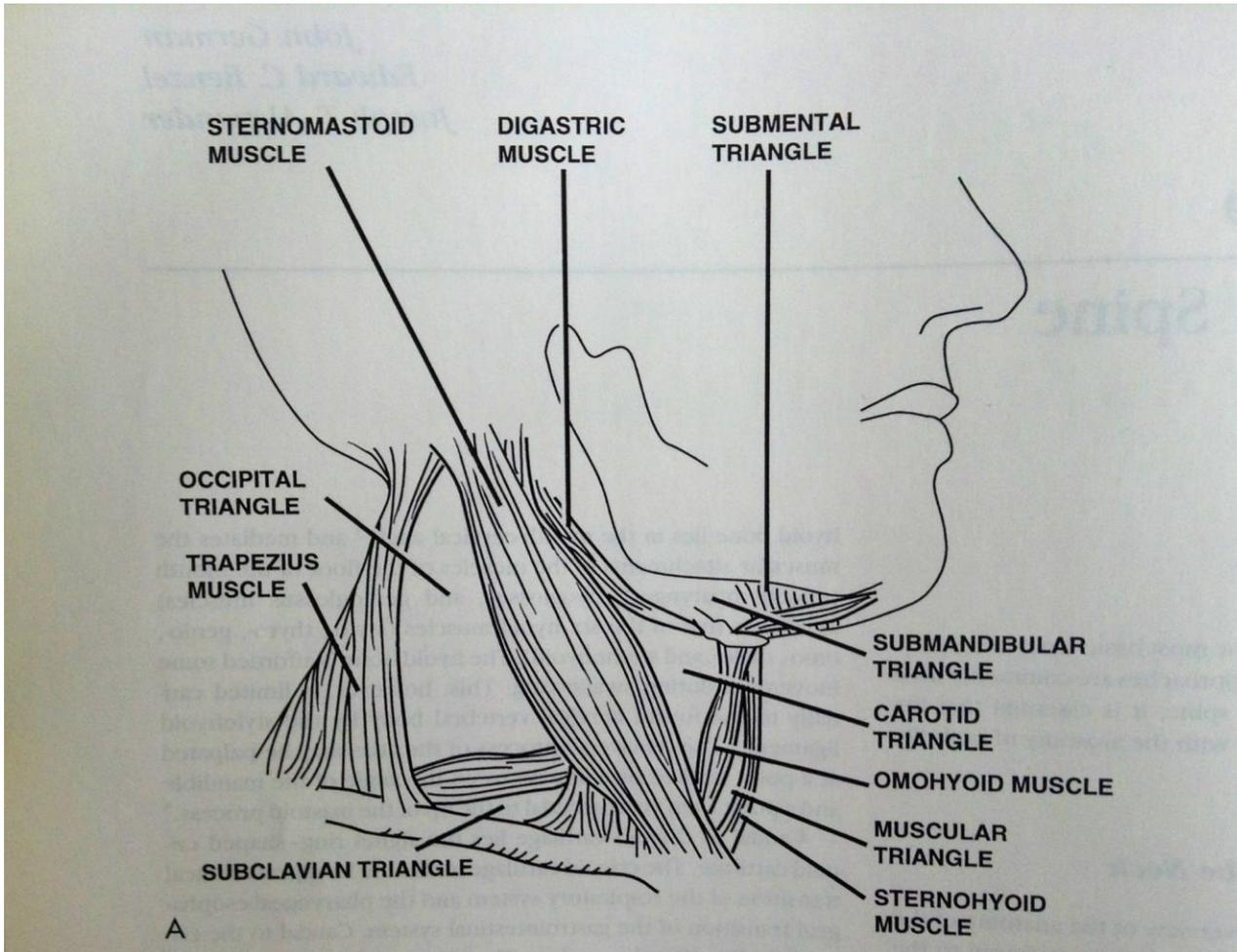

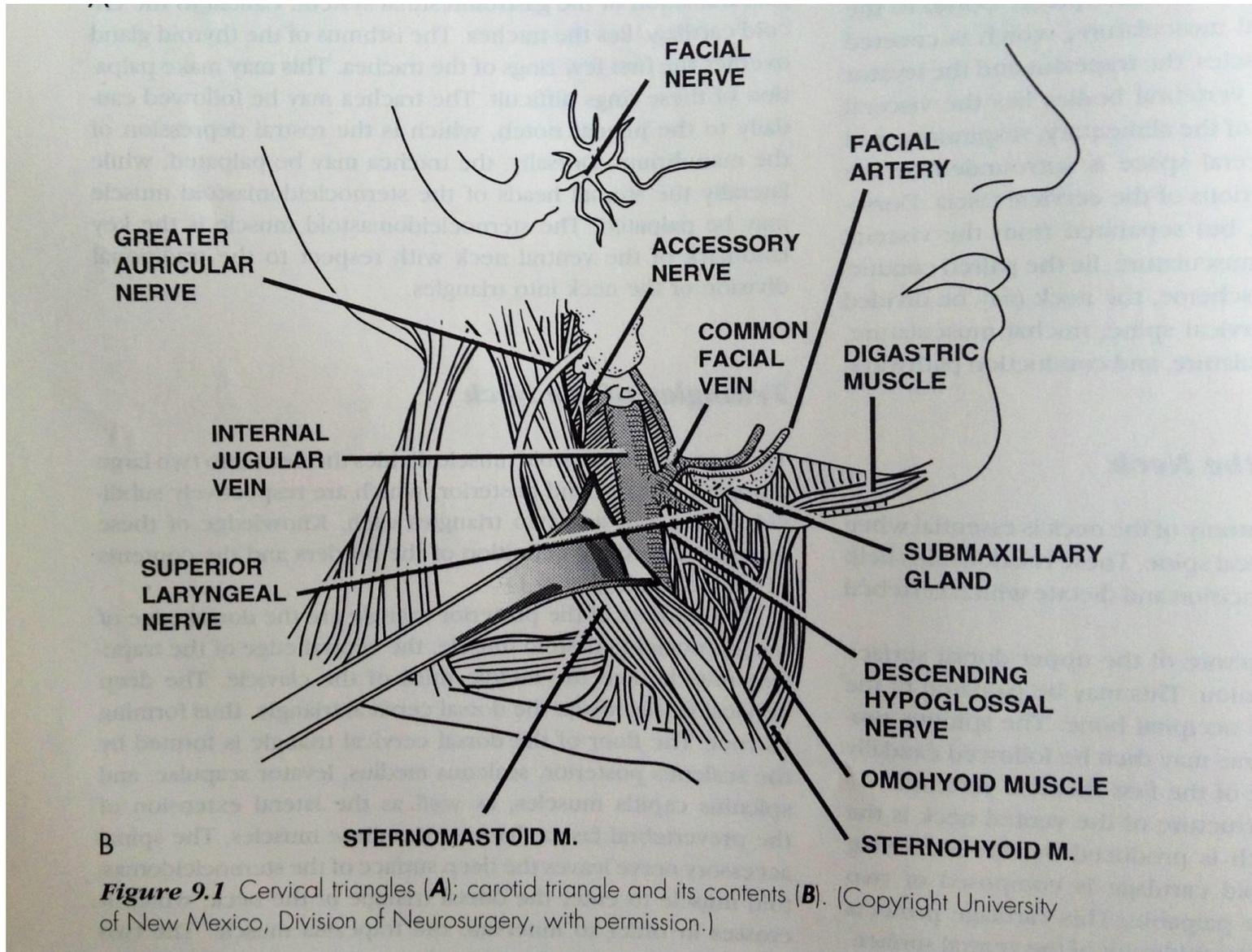

Figure 9.2 Cervical fascia. (Copyright University of New Mexico, Division of Neurosurgery, with permission.)



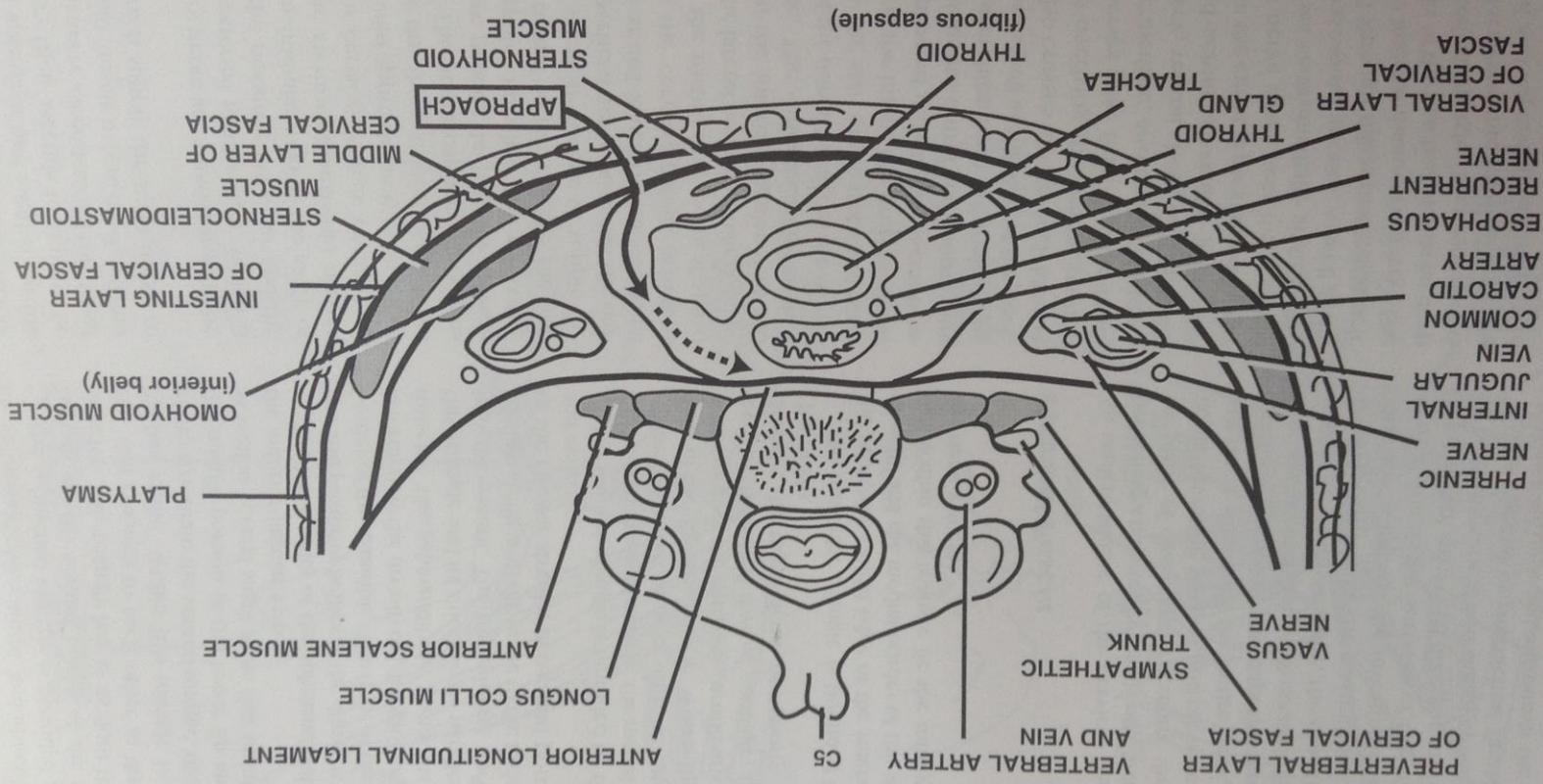

Anestesia y posición

- Anestesia general
- K9 o tubo en esófago
- Ligero antitrendelemburg
- Cabezal de Mayfield? Aro
- Cabeza en ligera hiperextensión, sin o con mínima rotación contralateral
- Tracción?
- Soporte interescapular y bajo cuello

Incisión

- Derecha?
- Izquierda?

- Oblicua PreECM
- Transversa (hacer marcación con Rx)

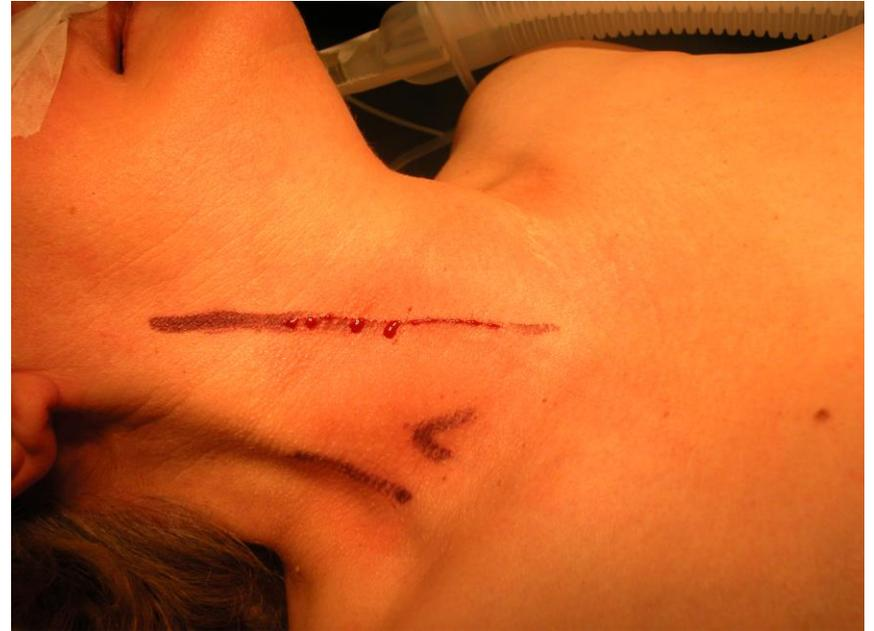

Disección (no hacer embudo!!!)

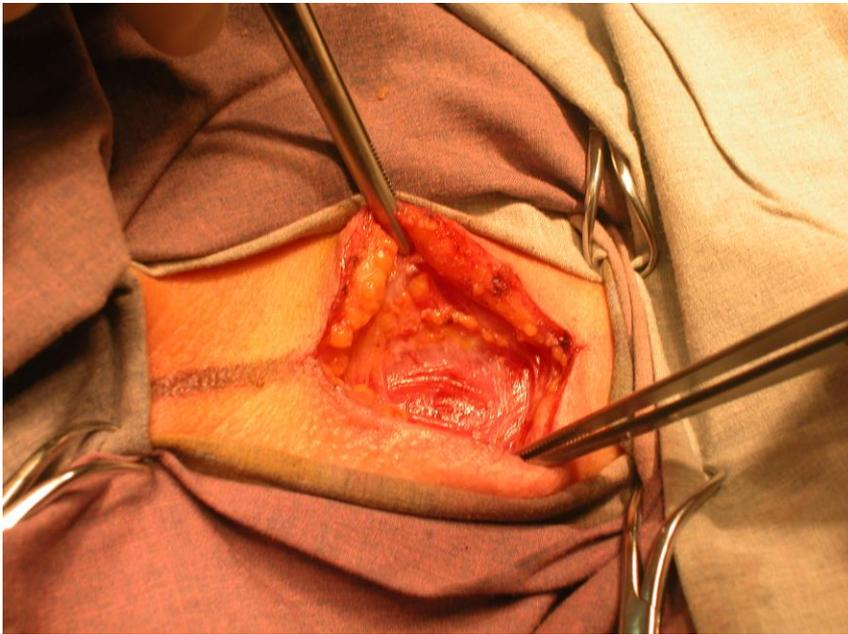

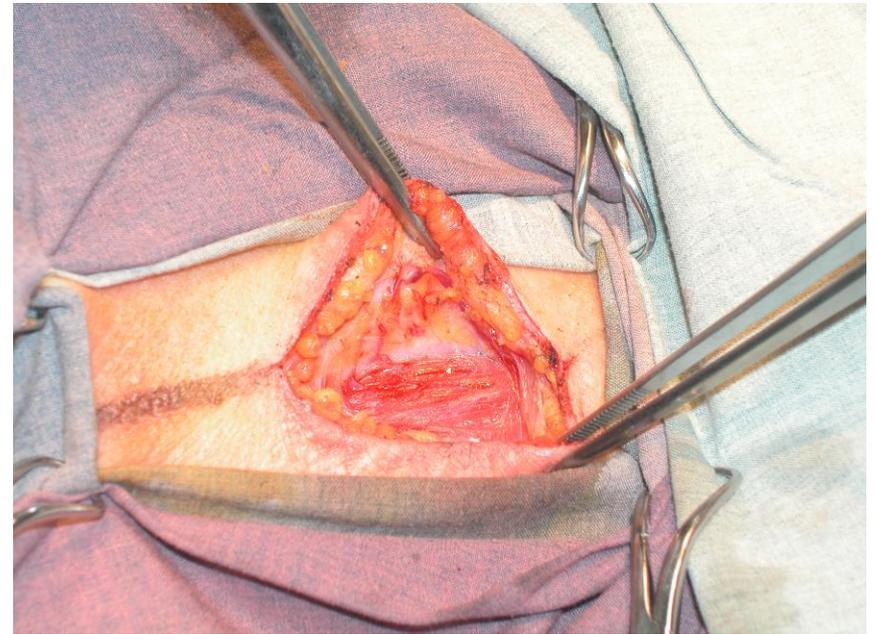

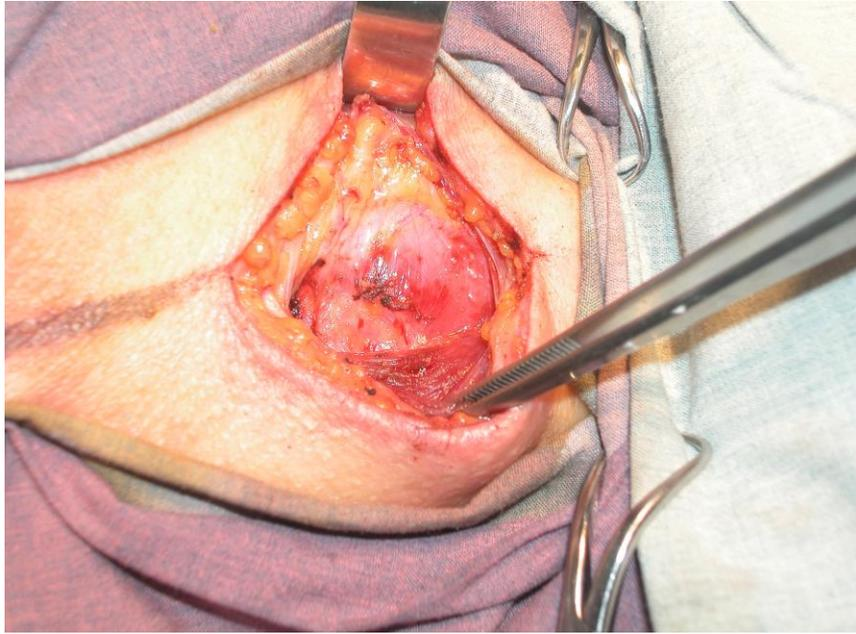

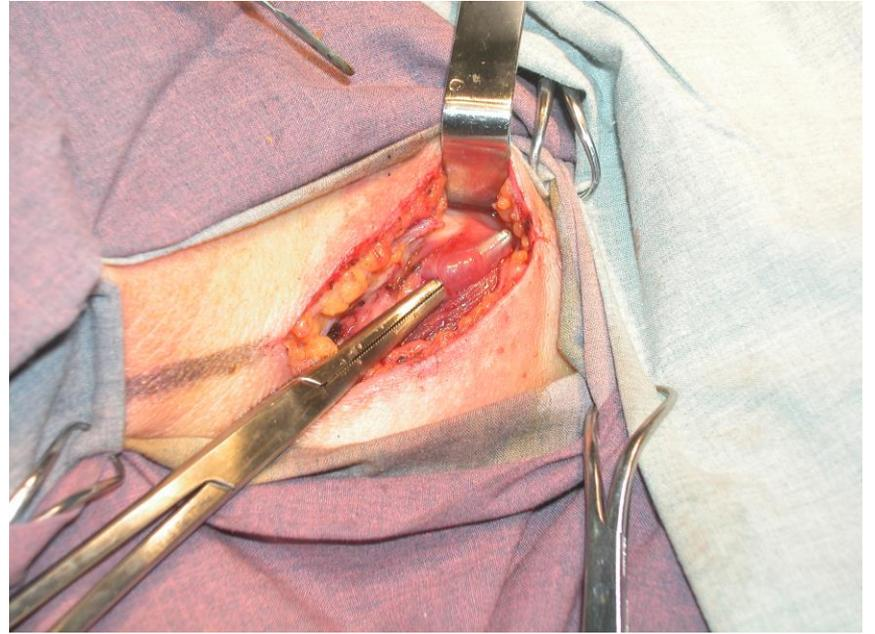

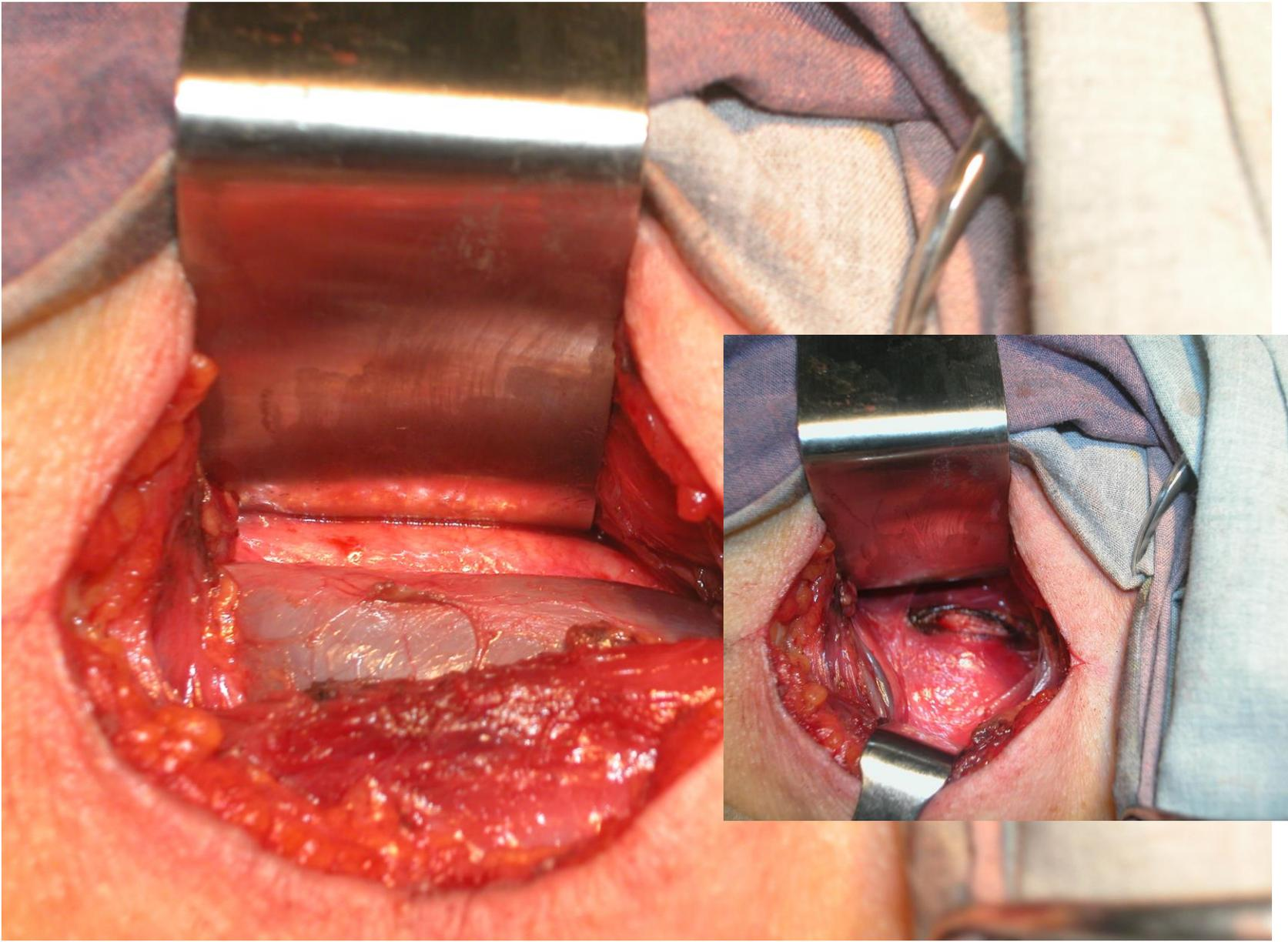

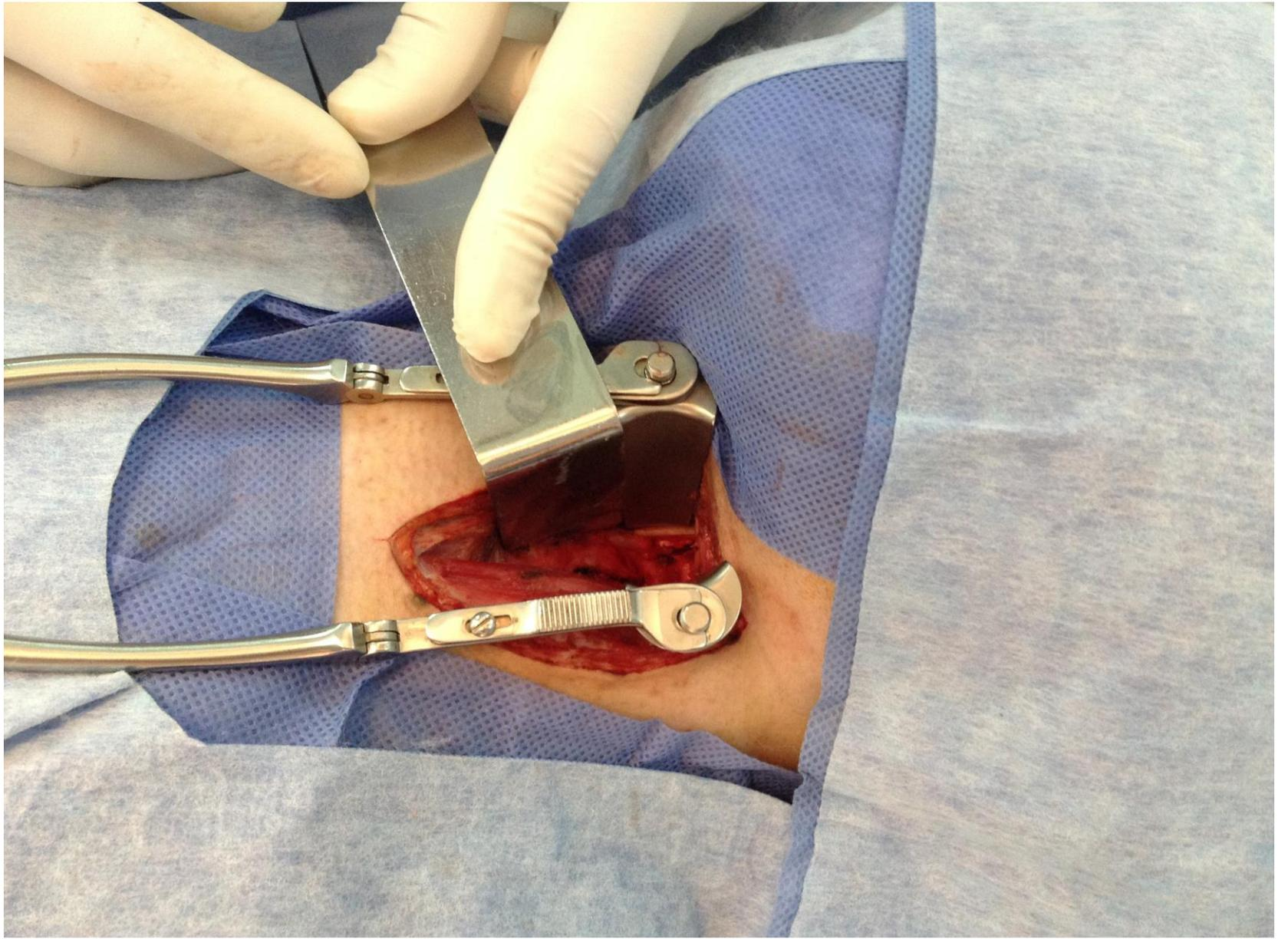

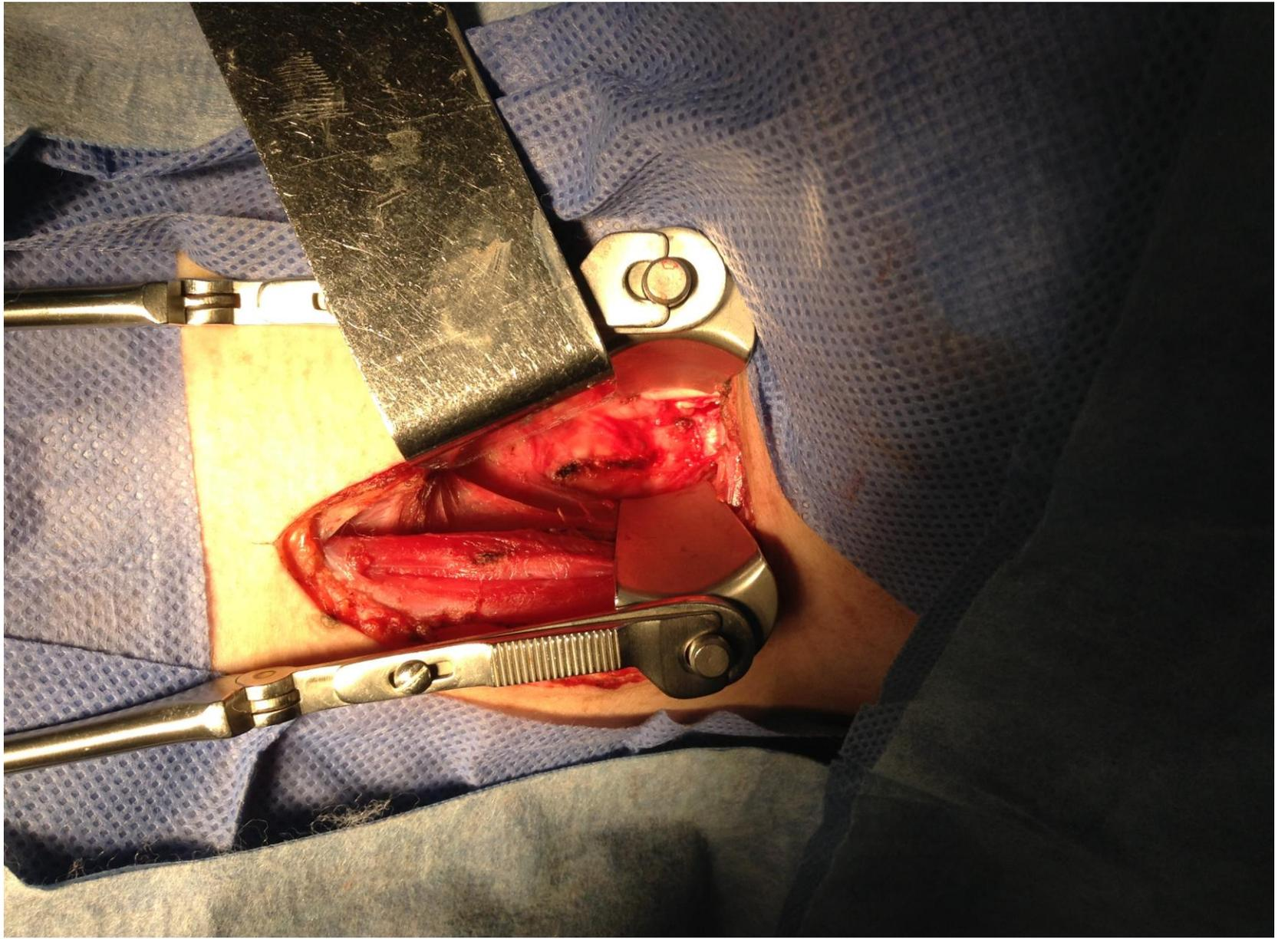

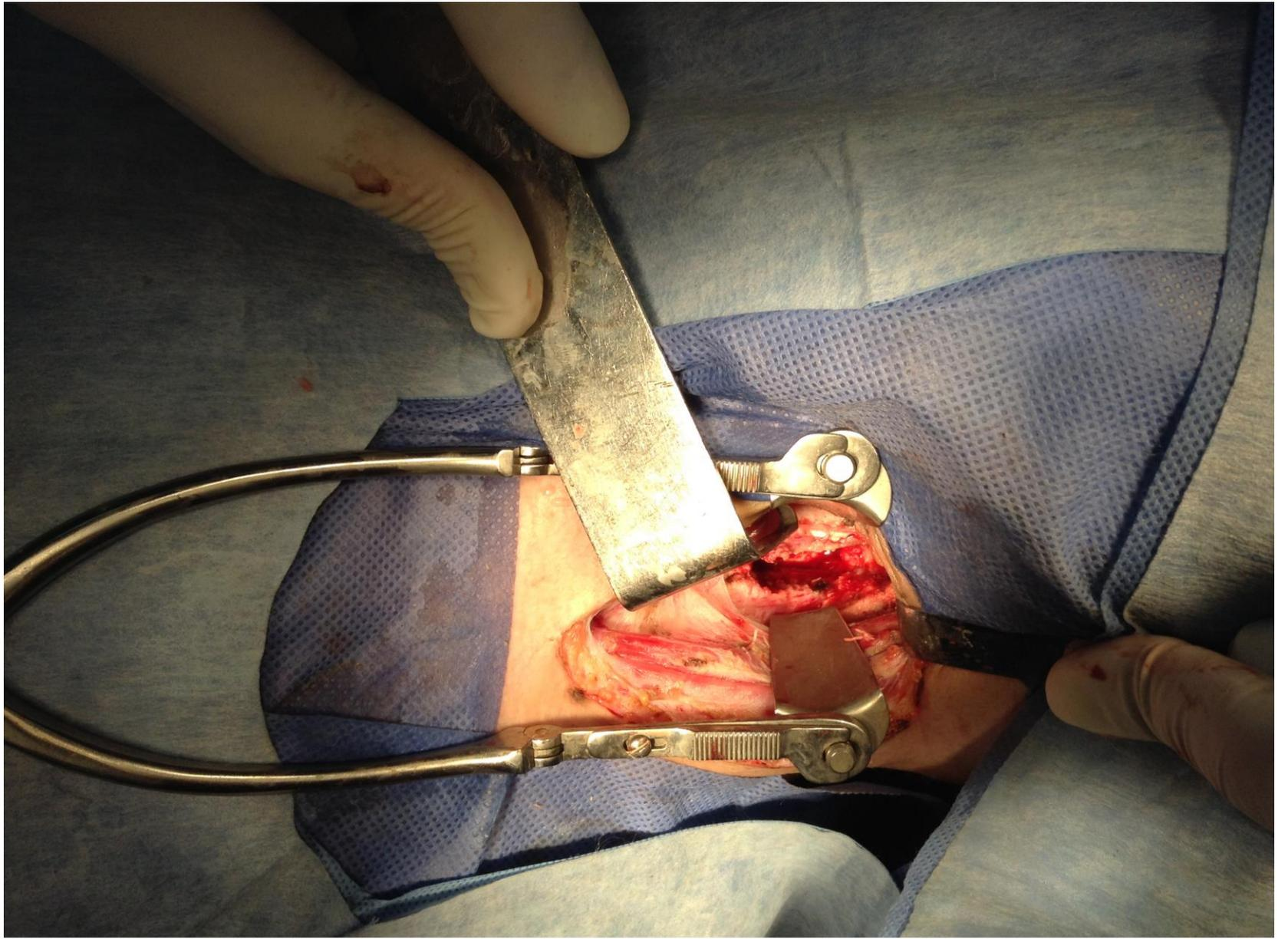

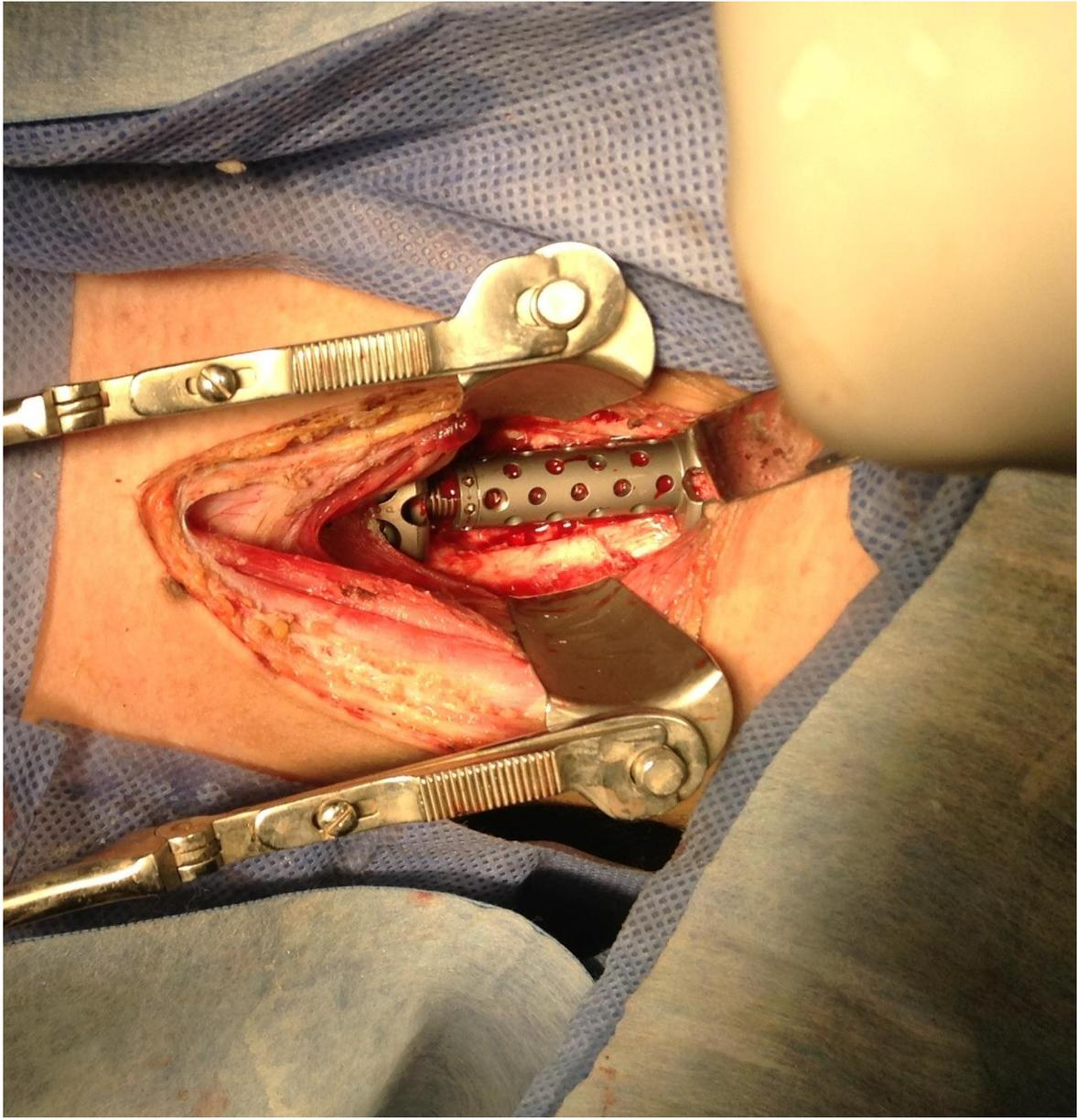

Sin fibero

CLINICA SAN CAMILO

20.08.2013

12:29:23



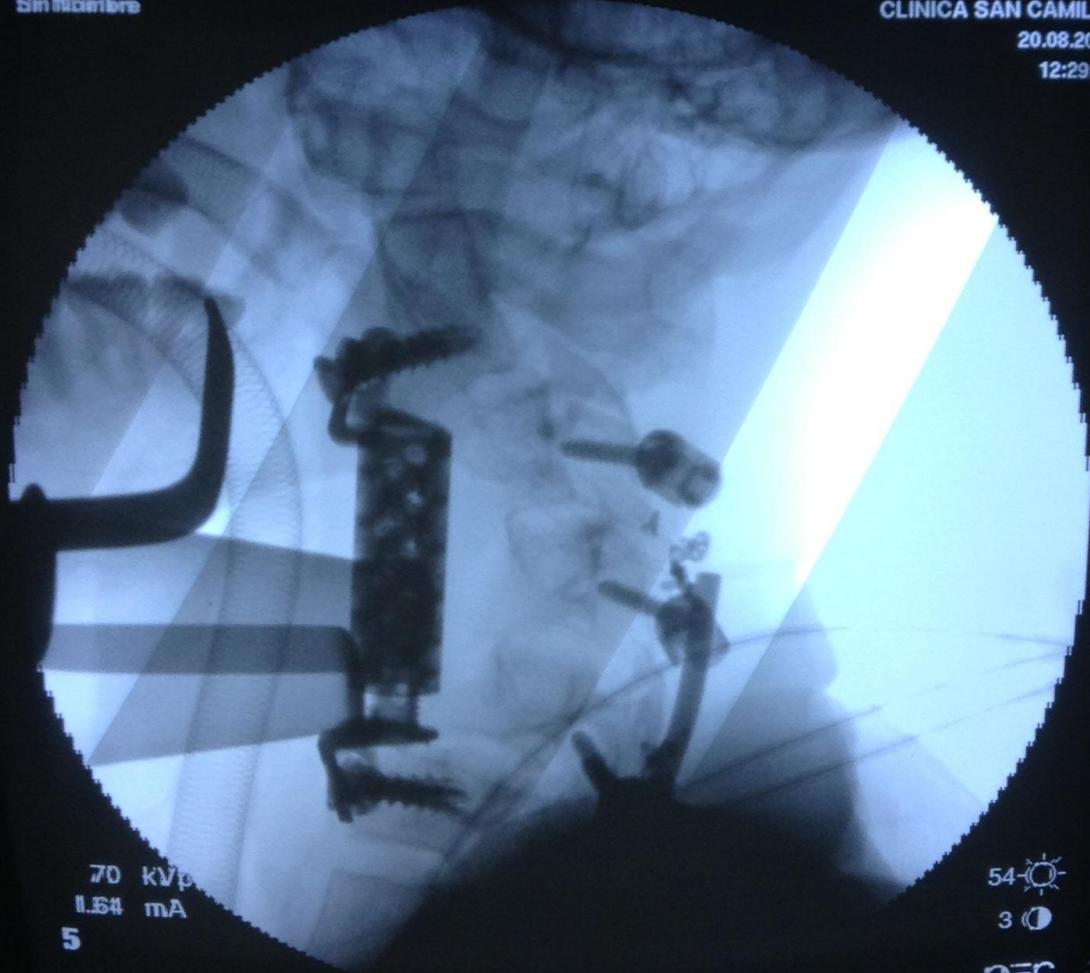

70 kVp
1.64 mA
5

54-☉
3 ●
DEC

25/1/06

Image 1
SAG T2

Image 1
SAG T1 SIN CTE

Sc 5
Im 1

LUNA JORGE (32A)
01-04-1974
1-12-2006
14/12/2006 0001
M

Sc 7
Im 1

LUNA JORGE (32A)
01-04-1974
1-12-2006
14/12/2006 0001
M

Sc 8
Im 1

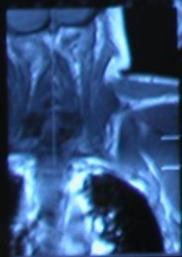

Image 1
SAG STIR

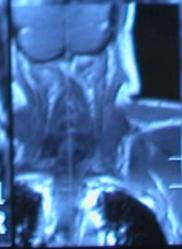

Image 1
SAG T1 CON CTE

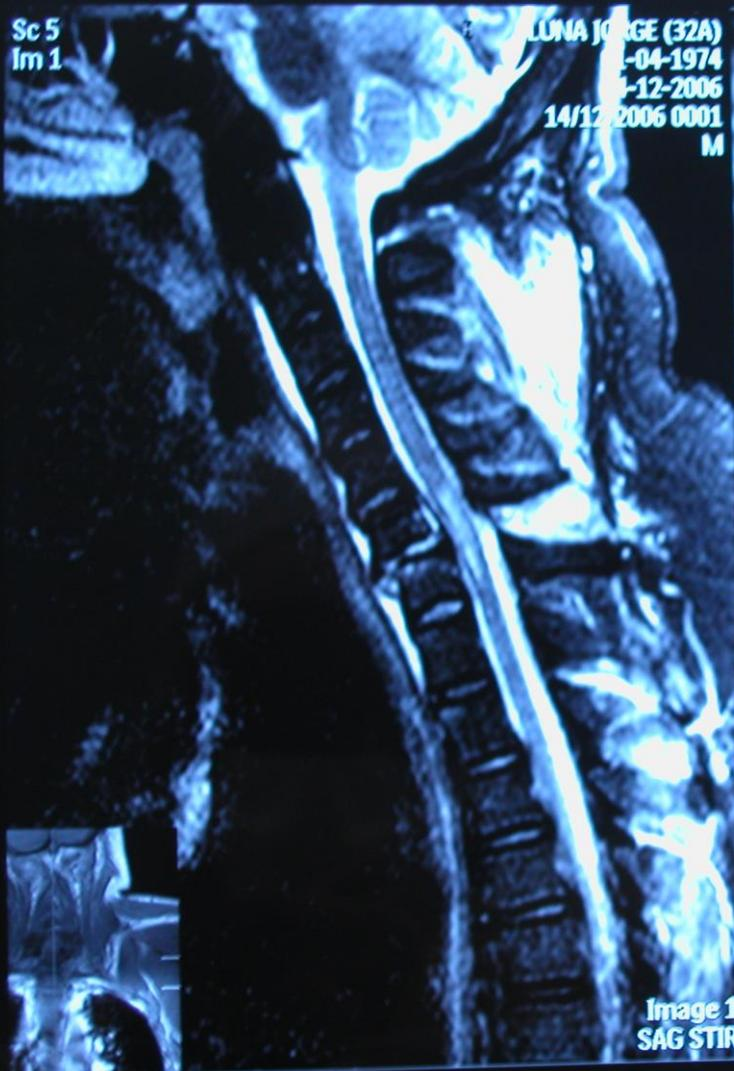

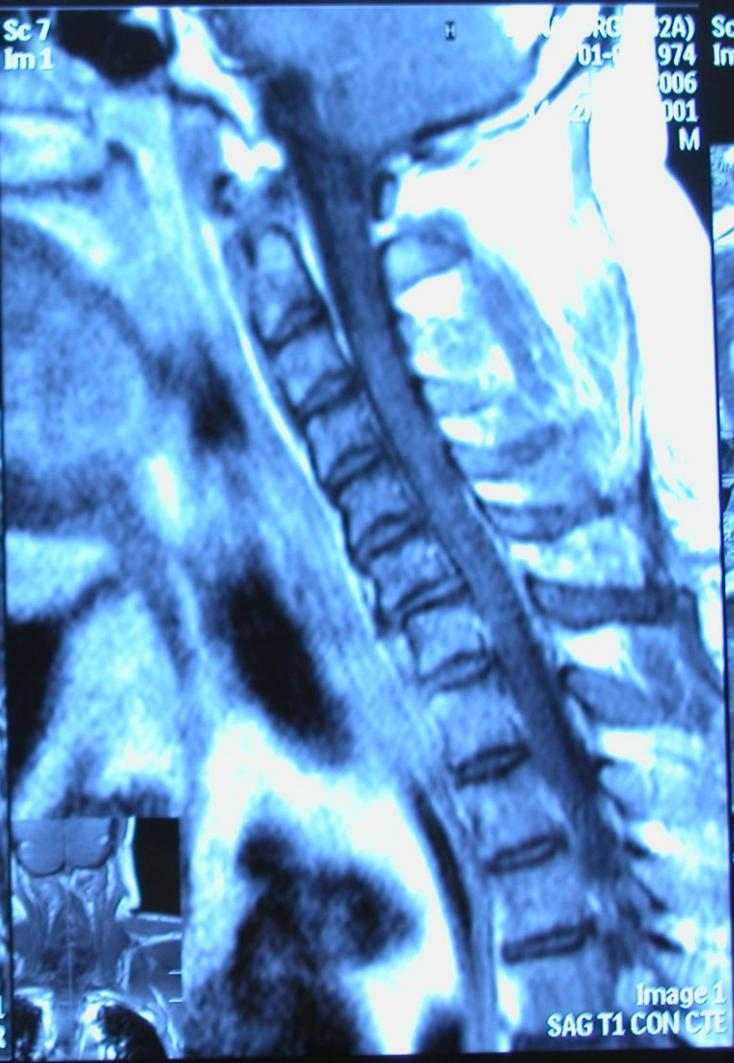

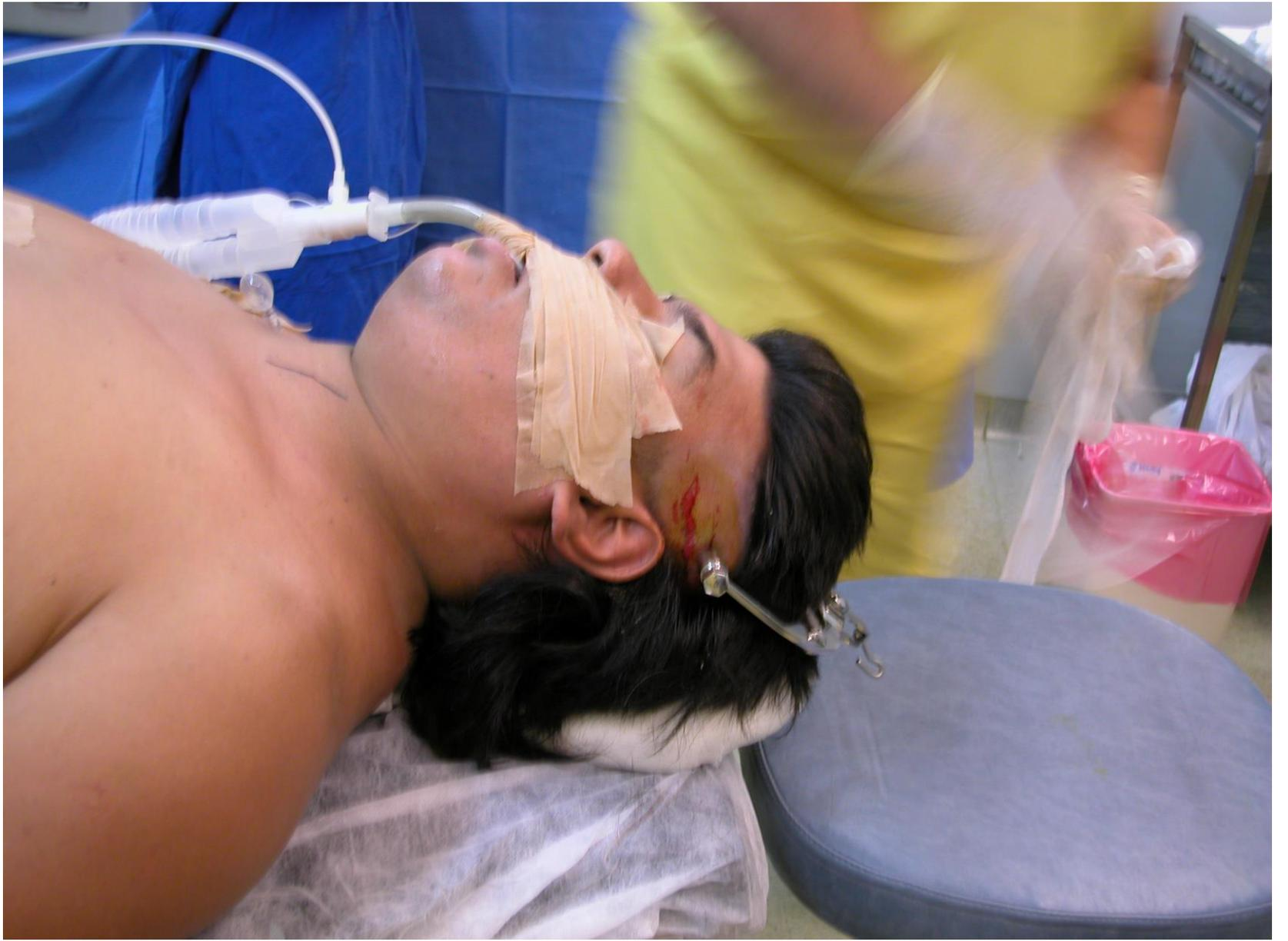

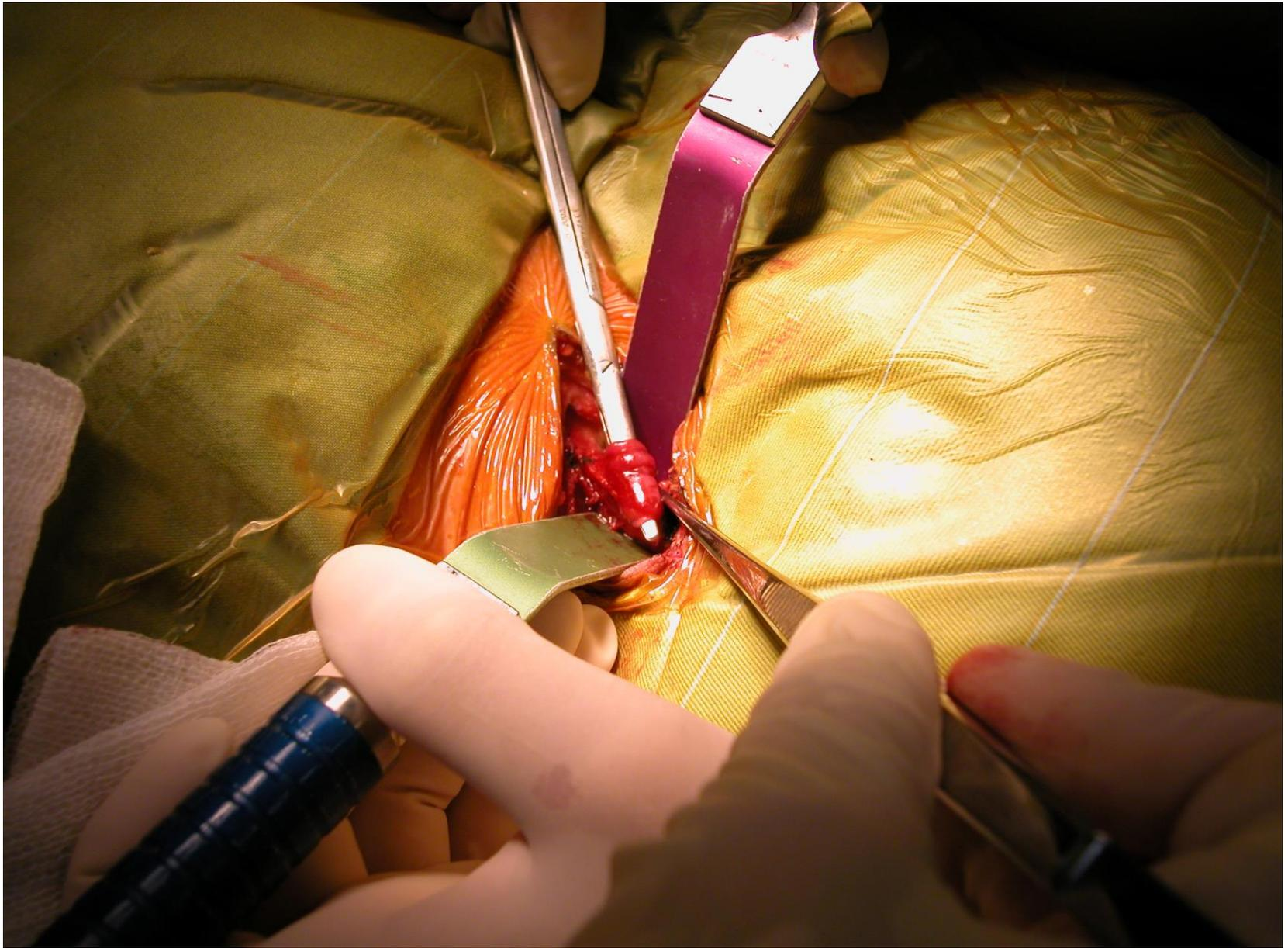

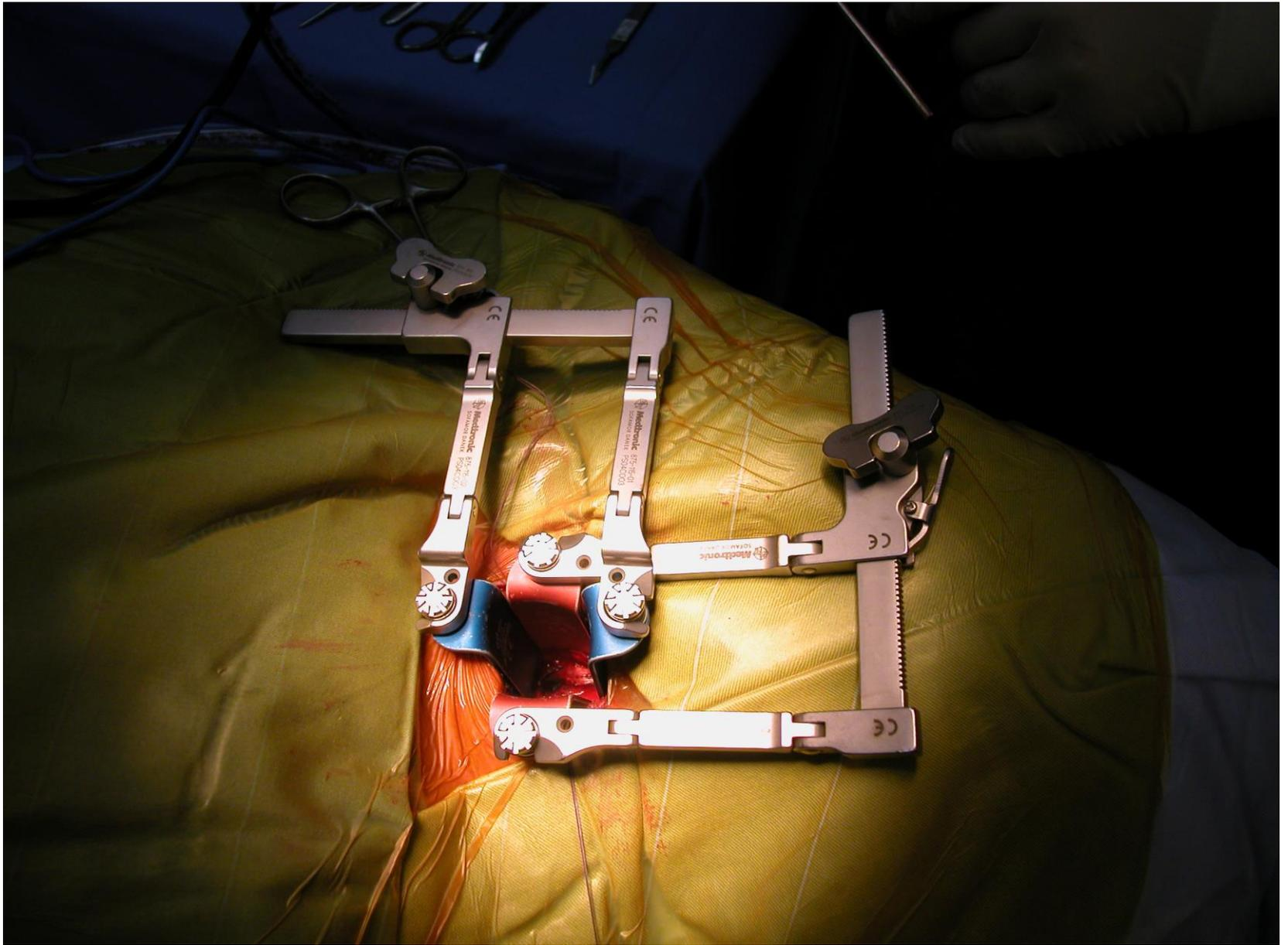

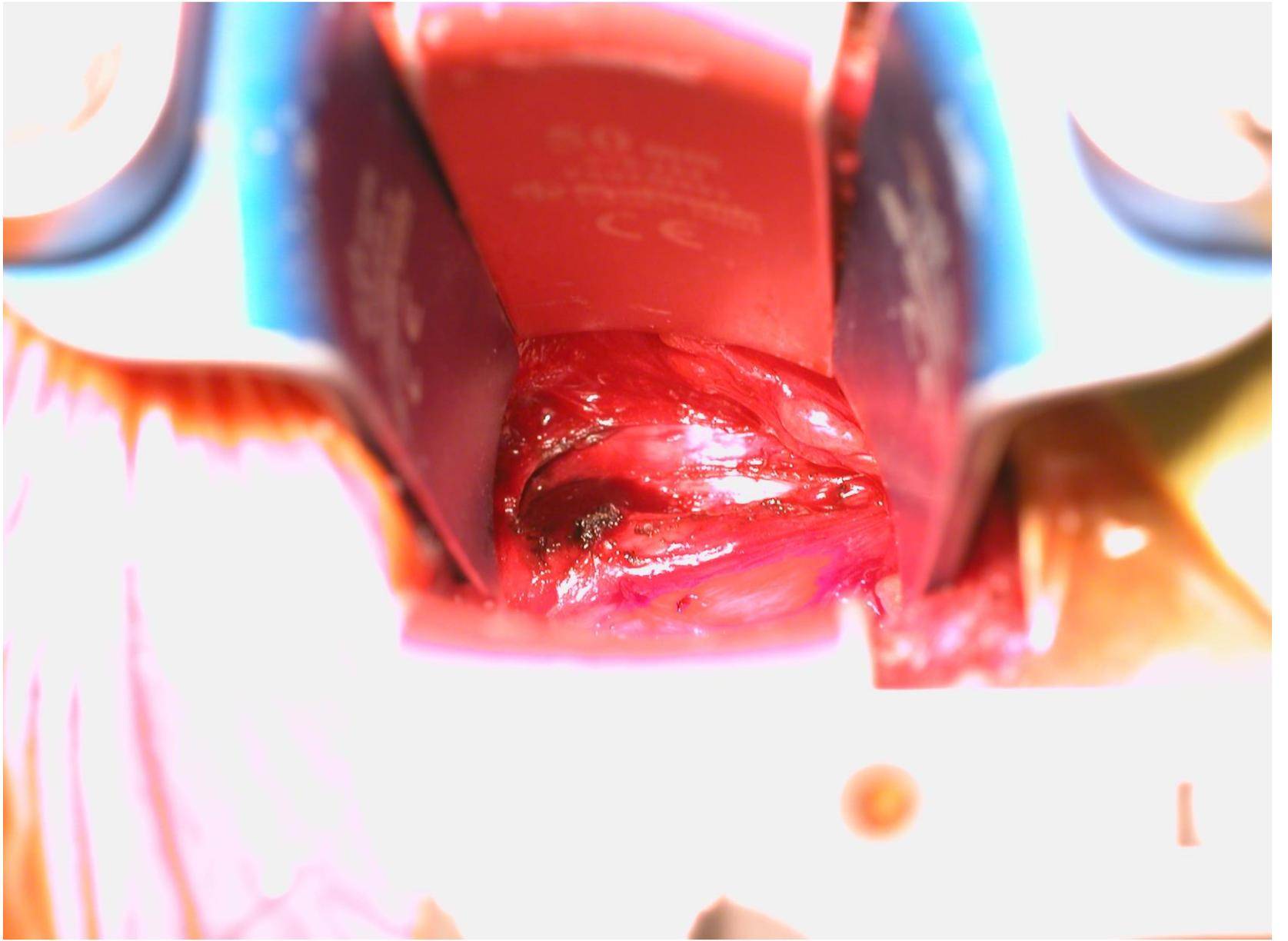

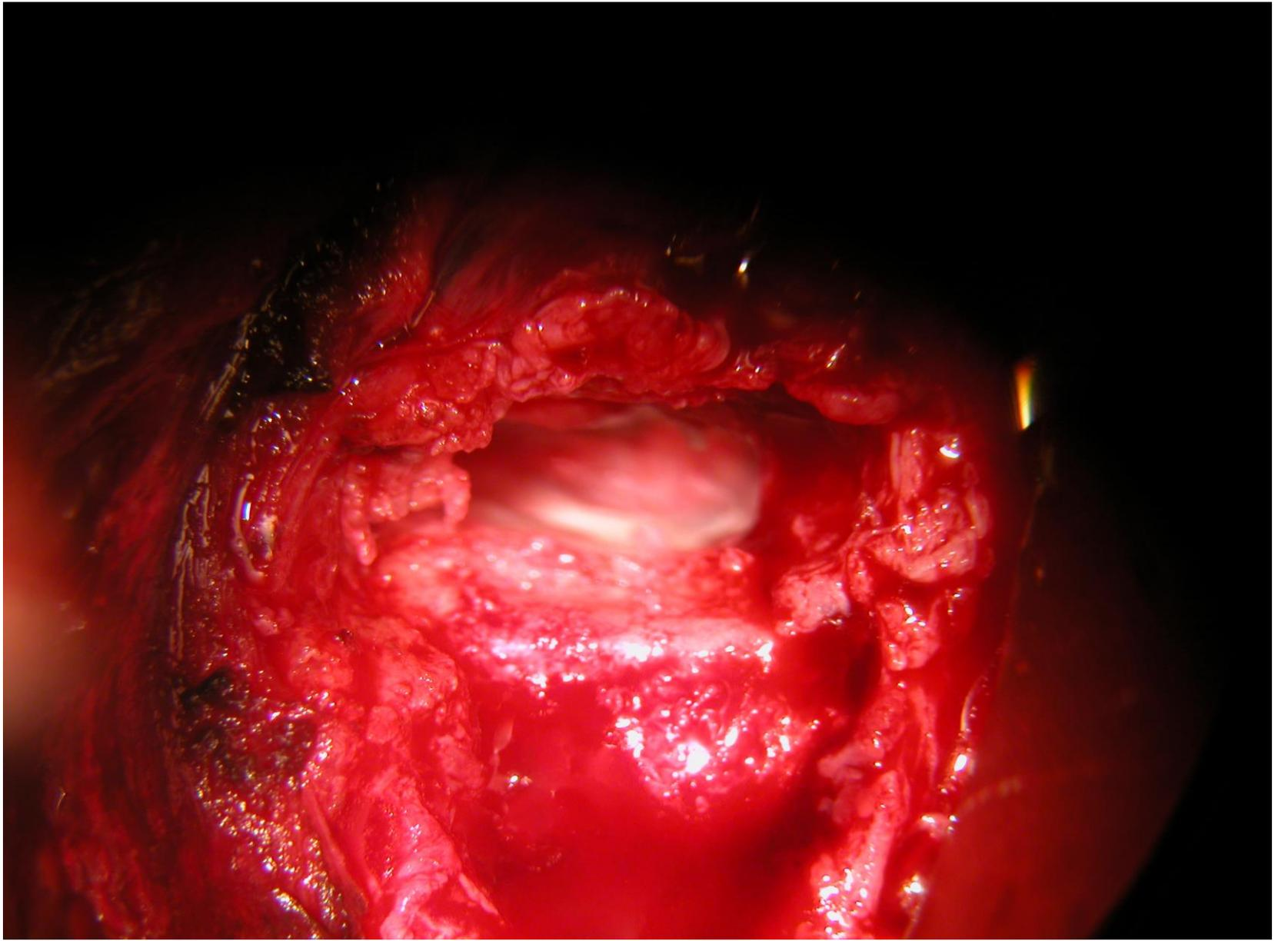

Distractor intersomático









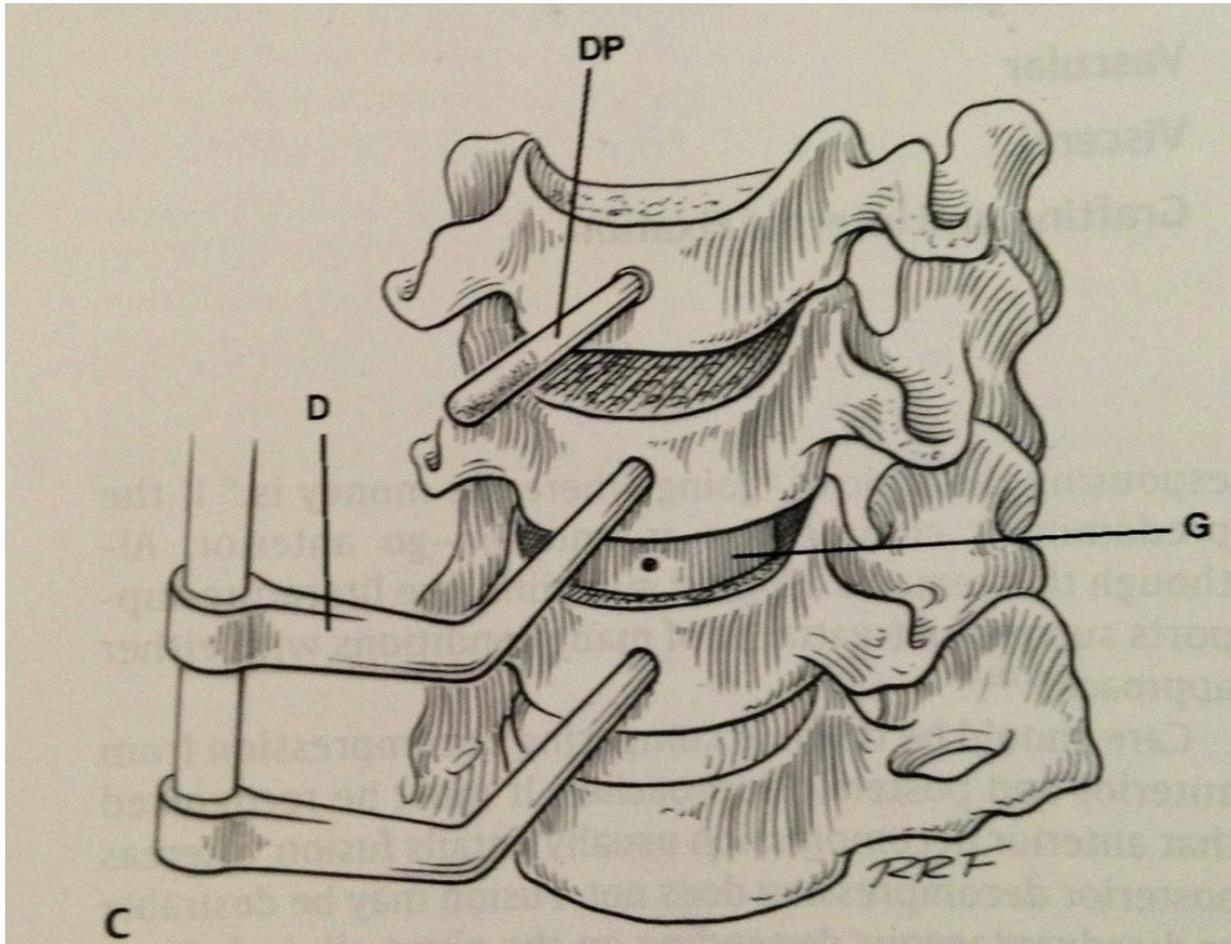

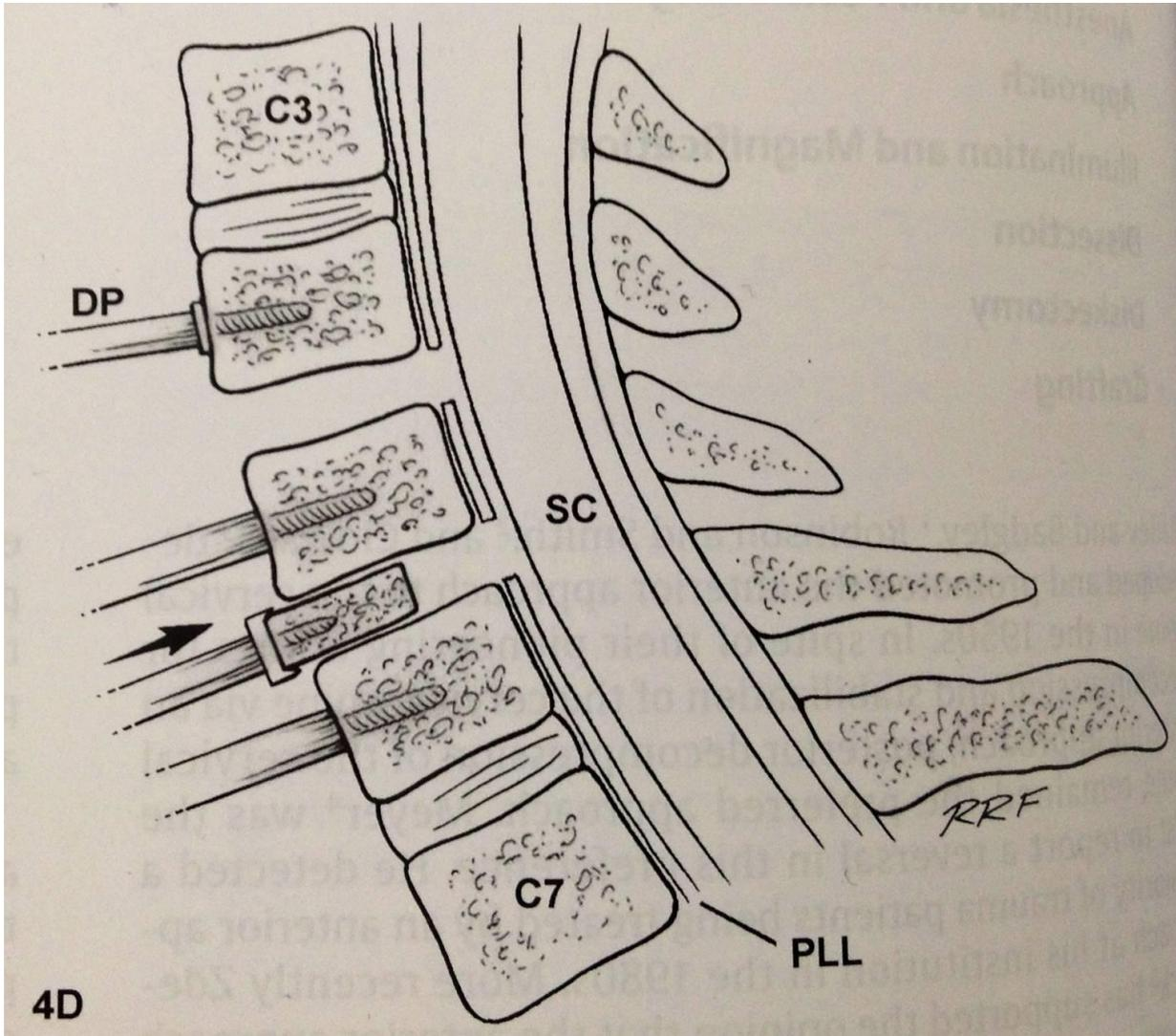

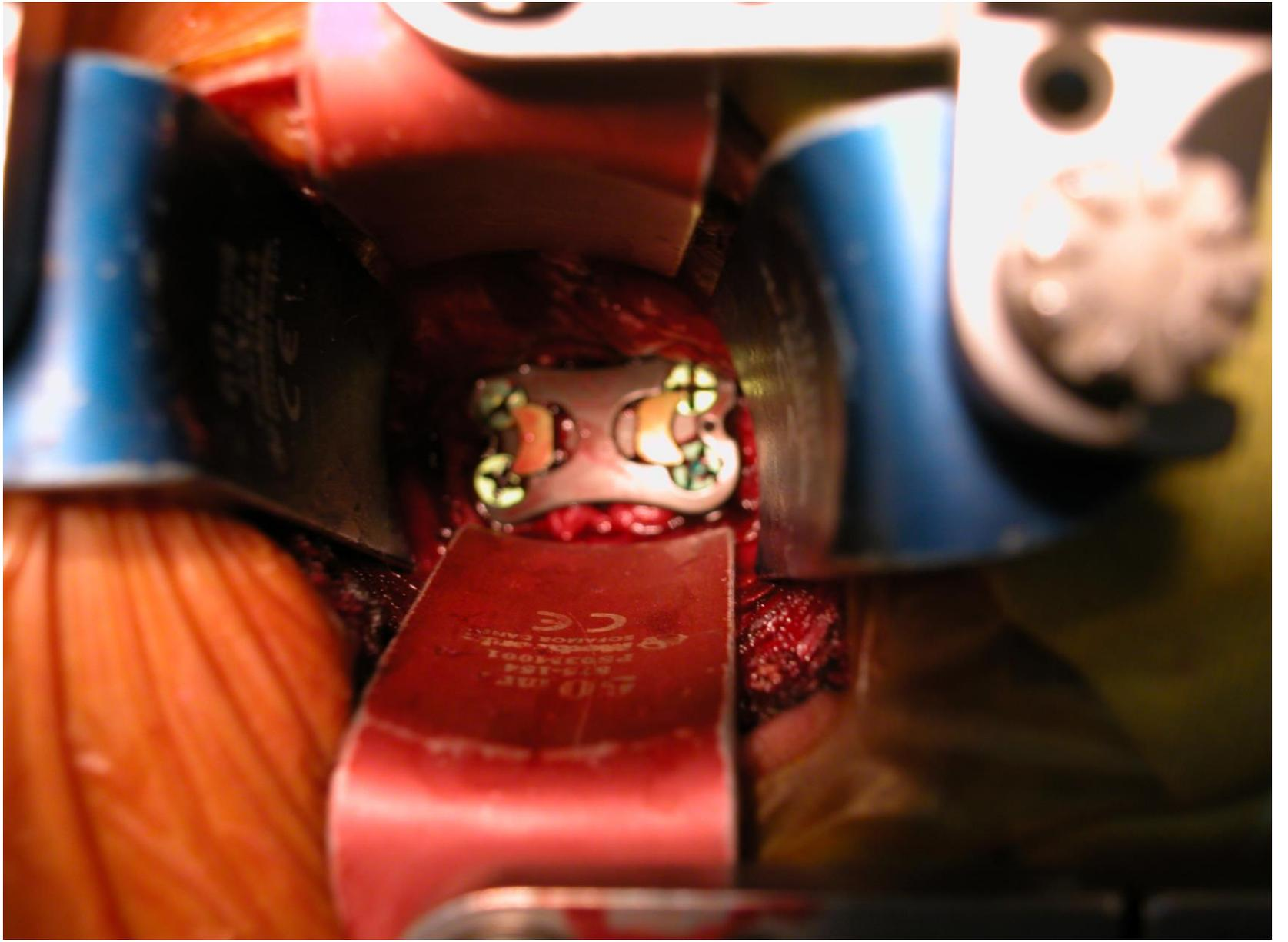

LUNA, JORGE 32A
9781 COL.CERVICAL
46007160

01/04/07
11:48:35AM
Slice 5/8



OPART
Investigaciones Medicas
LUNA, JORGE 32A
9781 COL.CERVICAL

01/04/07
11:57:02AM
Slice 5/8

46007160

DER
OPAR
46007160

OPAR
31720

Cierre

- Hemostasia con coag. Bipolar
- Drenaje?
- Cierre de TCS y piel (intradérmica)